NEERATI LAKSHMI

30/05/2024 10:33:51

60 Years

Female

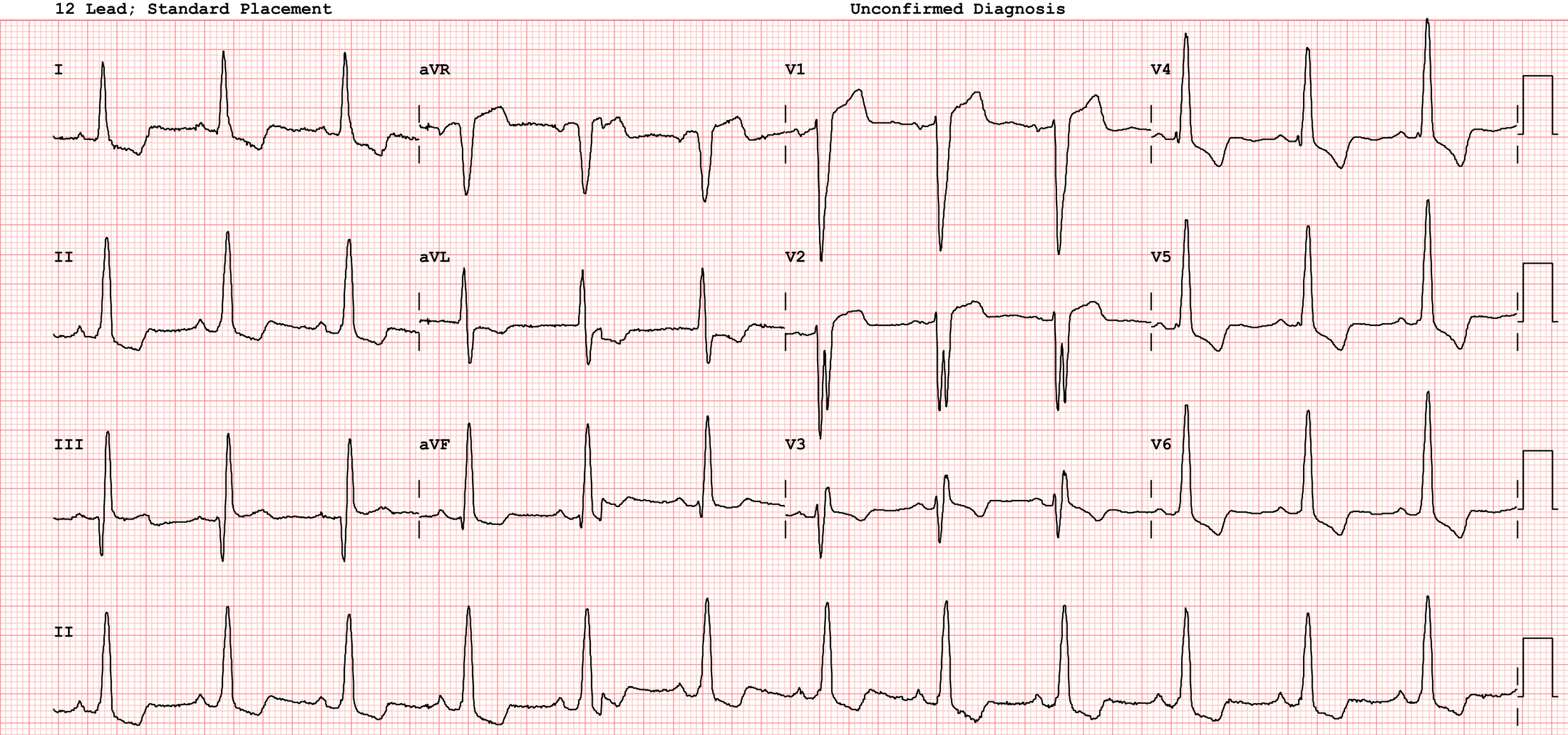
SRINIVASA HEART CENTRE,HNK,WGL.

Rate	73	. SINUS RHYTHM.....normal P axis, V-rate 50- 99
RR	822	. PROBABLE LEFT ATRIAL ENLARGEMENT.....P >50mS, <-0.10mV V1
PR	164	. LEFT BUNDLE BRANCH BLOCK.....QRSd>120, broad/notched R
QRSD	132	. BASELINE WANDER IN LEAD(S) V1
QT	396	
QTcB	437	
QTcF	423	
--AXIS--		
P	55	
QRS	52	
T	176	

- ABNORMAL ECG -

12 Lead; Standard Placement

Unconfirmed Diagnosis



Device: Speed: 25 mm/sec Limb: 10 mm/mV Chest: 10.0 mm/mV F 60~ 0.15-150 Hz 100B CL P?